

Published by Al-Nahrain College of Medicine ISSN 1681-6579 Email: Iraqi\_jms\_alnahrain@yahoo.com http://www.colmed-nahrain.edu.iq/

# D240 as a Potential Marker that Differentiate Verrucous Carcinoma from Squamous Cell Papilloma

## Bashar H Abdullah BDS PhD

Dept. of Oral and Maxillofacial Pathology, College of Dentistry, Baghdad University

## Abstract

Background Verrucous carcinoma is a distinct variant of oral squamous cell carcinoma characterized by slow growth and

rare metastases. It may present diagnostic difficulties as it may be inaccurately diagnosed as squamous cell

papilloma.

**Objective** The study performed a comparative immunohistochemical staining for both entities to obtain a possible

method of differentiation.

Methods The study involved 13 samples of oral verrucous carcinomas and 10 samples of oral squamous cell

papillomas which were stained immunohistochemically with antibodies to the lymphatic endothelial marker

D240.

**Results** In all samples, the entire epithelium of verrucous carcinomas was positively stained with D240 whereas only

the basal cell layer of squamous cell papillomas was positive.

Conclusion D240 could be used as a differentiating marker between oral verrucous carcinomas and squamous cell

papillomas.

**Keywords** Verrucous carcinoma, Squamous cell papillomas, D240.

## Introduction

Terrocous carcinoma (VC) is a rare variant of oral squamous cell carcinoma which was first described by ackerman in 1948 (1). It is distinct in its slow growth and ability to become locally aggressive if not treated properly. However, even with local tumors progression, regional or distant metastasis is rare (2). Its occurrence originally was related to the use of chewing tobacco or snuff, although this was never substantiated by epidemiologic controlled investigations. Moreover, HPV appears to be of etiologic significance <sup>(3)</sup>, although not supported universally. VC predominantly occurs in older people, the majority of cases being observed in individuals in their sixth decade or later, and has a higher incidence in males <sup>(4)</sup>.

On clinical examination, VC appears as a relatively well-circumscribed, elevated, nodular mass with a surface that may be pebbled, papillary, verrucous, or smooth. Depending on the degree of surface keratinization, it varies in color from white to red to admixtures of both <sup>(5)</sup>.

VC is broadly based and invasive, with plump papillary invaginations of thickened and infolding epithelium that lack the usual cytologic criteria of malignancy <sup>(4)</sup>. The exophytic surface is covered by abundant orthokeratin and/or parakeratin that also fill the crevices of deep surface invaginations. Because the lesions are well differentiated,

superficial biopsies often do not yield a diagnosis. Clinical correlation can be of great value because lesions tend to be more impressive visually than microscopically <sup>(5)</sup>.

The clinical and histologic differential diagnosis of VC includes benign and malignant squamous proliferations, including reactive inflammatory epithelial hyperplasia, squamous papilloma, conventional squamous cell carcinoma (SCC), and papillary squamous cell carcinoma (PSCC) (6). Lack of cellular atypia serves to rule out conventional SCC and PSCC wheras distinguishing VC from squamous papilloma and reactive inflammatory epithelial hyperplasia may be more problematic (4,7)

D240 is a monoclonal antibody to podoplanin, it was primarily employed as a specific marker for lymphatic vessels, however; it was shown to be of use as a differentiation marker in a number of tumors <sup>(8,9)</sup> and as a marker for malignant cells in other studies <sup>(10)</sup>.

This study compared the immunohistochemical staining pattern between VC and squamous cell papilloma using a lymphatic vessel marker (D240).

## Methods

The archives of the department of oral pathology at the college of dentistry / Baghdad University were retrospectively reviewed for formalin fixed – paraffin embedded biopsy samples for verrucous carcinomas and squamous cell papillomas. The samples were checked for size adequacy and fitness to the histological diagnostic criteria, three samples were excluded due to these reasons. Five µm thickness tissue sections were cut from each tissue sample and mounted on positively charged slides (Fisher scientific, USA).

Slides were baked in hot air oven at 65 °C overnight. Sections were sequentially dewaxed through a series of xylene, graded alcohol and water immersion steps. Endogenous peroxidase activity was blocked with 3% hydrogen peroxide followed by blocking the nonspecific antibody binding with normal goat serum this was followed

by the application of the primary antibodies for D240 (Dako Cytomation - USA) with a dilution of (1:100). Lymphatic vessels were considered as appositive control to the marker. The slides were incubated for 1 h at 37 °C and then kept at 4°C in a humid chamber overnight. Next day, after washing with PBS, biotinylated antimouse IgG were applied to the sections, incubated and rinsed with a stream of PBS. Conjugated antibodies were visualized with DAB chromogen. Sections were counterstained with Mayer's hematoxylin for 1-2 min, dehydrated and mounted. Then microscopical examination of the slides was performed.

#### Results

The archival review resulted in tissue samples from twenty three patients, thirteen of verrucous carcinomas and ten of squamous cell papillomas (Table 1 and figures 1, 2, 7, 8).

Diffuse positive immunohistochemical staining was shown in all verrucous carcinoma tissue samples extending from epithelial top to bottom in addition to strong positivge staining of the small sized lymph vessels in the underlying connective tissue stroma (Figures 3-6). Whereas only the basal cell layer of the squamous cell papilloma tissue samples showed positivity for D240 monoclonal antibody with strong positivity in large lymph vessels at the intervening papillae and underlying connective tissue stroma (Figures 9-12).

Table 1. Study samples' age and sex

| Tissue | No  | Age (years) | Sex    |      |
|--------|-----|-------------|--------|------|
| sample | No. |             | Female | Male |
| VC     | 13  | 56.07±16.32 | 5      | 8    |
| SCP    | 10  | 26±17.66    | 4      | 6    |

VC = Verrucous carcinoma, SCP = Squamous cell papilloma

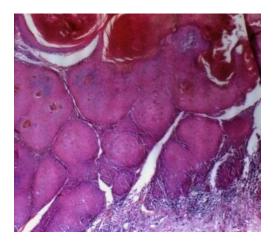

Figure 1. Verrucous carcinoma with surface keratin (H&E) X40

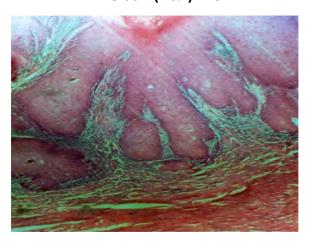

Figure 2.Verrucous carcinoma showing bulbous rete ridges and subepithelial infiltration of inflammatory cells (H&E) X40

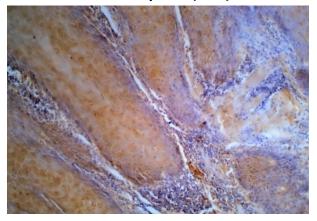

Figure 3. Verrucous carcinoma demonstrating diffuse staining pattern throughout the epithelial layers (Immunohistochemistry with D2-40) X100

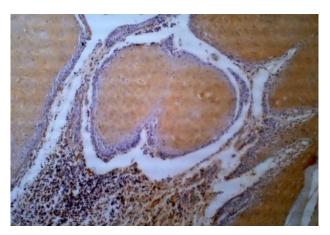

Figure 4: Verrucous carcinoma demonstrating diffuse staining pattern throughout the epithelial layers (Immunohistochemistry with D2-40) X100

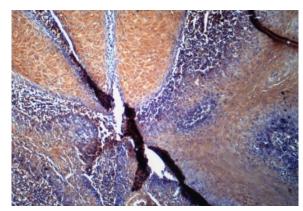

Figure 5. Diffuse tumor cell positivity of verrucous carcinoma and positive small lymphatic vessels peritumorally (Immunohistochemistry with D2-40) X200

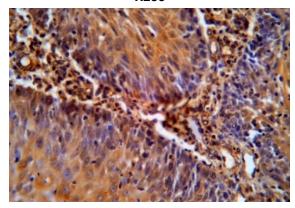

Figure 6. Advanced front of verrucous carcinoma with diffuse positivity for D2-40 antibodies with immunopositive small lymphatic vessels in-between (Immunohistochemistry with D2-40) X400

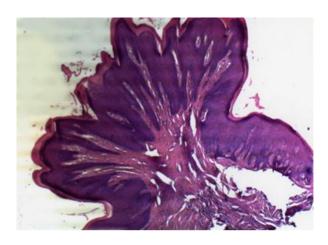

Figure 7. Squamous cell papilloma (H&E) X40

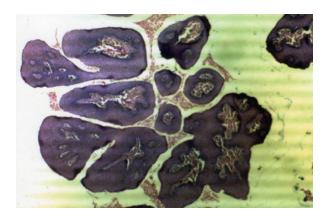

Figure 8. Squamous cell papilloma cut in cross section (H&E) X40

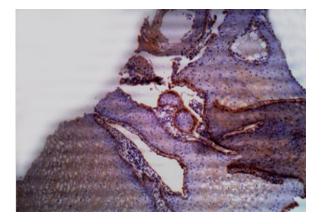

Figure 9. Strong basal cell positivity in squamous cell papilloma tissue sample (Immunohistochemistry with D2-40) X100

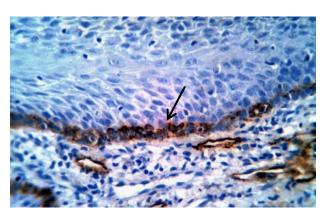

Figure 10. Squamous cell papilloma tissue sample demonstrating strong basal cell positivity with numerous positive subepithelial lymph vessels (Immunohistochemistry with D2-40) X400

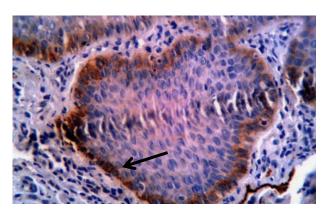

Figure 11. D2-40 immunopositivity confined to the basal cell layer in a squamous cell papilloma tissue sample (Immunohistochemistry with D2-40) X400

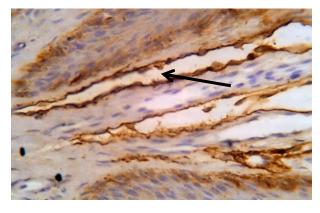

Figure 12. D2-40 positive large lymphatic vessels between positive basal cell layer in a squamous cell papilloma tissue section (Immunohistochemistry with D2-40) X400

## Discussion

Verrucous carcinoma has been the subject of a debate concerning its diagnostic features and mode of treatment since its discovery (1,4). It is a differentiated variant of squamous cell carcinoma and may present diagnostic difficulties as it may be erroneously diagnosed as squamous papilloma (11). Determining the DNA content by nuclear cytometry on Feulgen-stained histologic sections has been reported to be diagnostically useful in detecting cells with abnormal DNA content in VC; this finding may be helpful in differentiating VC from benign lesions (12). Recording nuclear size with image analysis has been suggested to be helpful in differentiating VC from squamous papilloma, as the cells in VC are, in general, larger (>300  $\mu$ m) than those in papillomas (<250  $\mu$ m) (11). D240 is a monoclonal antibody directed against podoplanin, which is а 38 kDa transmembrane glycoprotein (13) which has been reported to be expressed occasionally in normal epidermal basal cells (14). It is widely used as a specific marker for lymphatic endothelial cells and lymphangiogenesis in many species, as podoplanin is expressed on lymphatic but not on blood vessel endothelium (15) which was demonstrated in the lymphatic and vascular endothelial cells in this study, moreover; it has been reported to be upregulated in human squamous cell carcinomas (14). This study is the first of its kind describing IHC monoclonal antibodies verrucous of D240 carcinoma in comparison to squamous cell papilloma. Previous studies were either based on cytomorphological features or counting mitotic figures (11,12), immunohistochemical staining with D240 showed positivity confined to the basal cell layer in all the samples of squamous cell papillomas whereas the positive staining in verrucous carcinoma samples involved all the layers of epithelium, reflecting the disparity of the epithelia amid the lesions and facilitating their differentiation. The resulting staining pattern could be attributed to normal physiologic regeneration within basal cell layer in normal

epithelium and, in this study; squamous cell papilloma epithelium.

Consequently, and with no statistical analysis required, this method of comparative staining could be used to differentiate verrucous carcinomas from squamous cell papillomas.

#### References

- **1.** Ackerman L. Verrucous carcinoma of the oral cavity. Surgery. 1948; 23: 670-8.
- 2. Oliveira DT, De Moraes RV, Fiamengui Filho JF, et al. Oral verrucous carcinoma: a retrospective study in São Paulo Region, Brazil. Clin Oral Investig. 2006; 10 (3): 205-9.
- **3.** Fliss DM, Noble-Topham SE, Mclachlin CM, et al. Laryngeal verrucous carcinoma: A clinicopathologic study and detection of human papillomavirus using polymerase chain reaction. Laryngoscope. 1994; 104: 146-52.
- **4.** Rosai J. Rosai and ackerman's surgical pathology. 10<sup>th</sup> Ed. 2012.
- Mills SM. (eds.). Sternberg diagnostic surgical pathology.
  Philadelphia: Lippincott Williams & Wilkins, 2010; p. 789-91
- Barnes L, Eveson JW, Reichart P. World Health Organization Classification of Tumours. Pathology and Genetics. Tumors of the Head and Neck. Lyon: IARC Press, 2005; p. 175.
- **7.** Hunt JL. Immunohistology of head and neck neoplasms. In: DABBS D (eds.): Diagnostic immunohistochemistry. 3<sup>rd</sup> ed. Philadelphia: Saunders, 2010; p. 260.
- **8.** Plaza J A, Ortega P F, Bengana C, et al. Immunolabeling pattern of podoplanin (D2-40) may distinguish basal cell carcinomas from trichoepitheliomas: a clinicopathologic and immunohistochemical study of 49 cases. Am J Dermatopathol. 2010; 32(7): 683-7.
- **9.** Chu AY, Litzky LA, Pasha TL, et al. Utility of D2-40, a novel mesothelial marker in the diagnosis of malignant mesothelioma. Modern Pathol. 2005; 18: 105-10.
- 10. Sarkis SA, Abdullah BH, Abdulmajeed BA, et al. Immunohistochemical expression of epidermal growth factor receptor (EGFR) in oral squamous cell carcinoma in relation to proliferation, apoptosis, angiogenesis and lymphangiogenesis. Head Neck Oncol. 2010 Jun 25; 2: 13.
- **11.** Cooper JR, Hellquist HB, Michaels L. Image analysis in the discrimination of verrucous carcinoma and squamous papilloma. J Pathol. 1992; 166 (4): 383-7.
- **12.** Ferlito A, Antonutto G, Silvestri F. Histological appearances and nuclear DNA content of verrucous squamous cell carcinoma of the larynx. ORL J Otorhinolaryngol Relat Spec. 1976; 38: 65-85.
- **13.** Wicki A, Christofori G. The potential role of podoplanin in tumour invasion. Br J Cancer. 2007; 96 (1): 1-5.

- **14.** Schacht V, Dadras SS, Johnson LA, et al. Up-regulation of the lymphatic marker podoplanin, a mucin-type transmembrane glycoprotein, in human squamous cell carcinomas and germ cell tumors. Am J Pathol. 2005; 166: 913-21.
- **15.** Breiteneder-Geleff S, Soleiman A, Kowalski H, et al. Angiosarcomas express mixed endothelial phenotypes of blood and lymphatic capillaries: podoplanin as a specific marker for lymphatic endothelium. Am J Pathol. 1999; 154: 385-94.

Correspondence to Dr. Bashar H Abdullah E-mail: drbashar69@yahoo.com Received 26<sup>th</sup> Jan. 2012: Accepted 11<sup>th</sup> Apr. 2012