

Published by Al-Nahrain College of Medicine ISSN 1681-6579 Email: iraqijms@colmed-alnahrain.edu.iq http://www.colmed-nahrain.edu.iq

# Ultrasound versus Magnetic Resonance Cholangio-Pancreatography in the Diagnosis of Suspected Extra-hepatic Intrinsic Biliary Obstruction

### Mohammed A. Kadhim MBChB FIBMS

Section of Radiology, Dept. of Surgery, College of Medicine, Al-Nahrain University

#### Abstract Evaluation of obstructive jaundice is a common clinical problem. Background To compare diagnostic accuracy, sensitivity and specificity of ultrasound and Magnetic Resonance Objective Cholangio-Pancreatography in the diagnosis of intrinsic obstructive biliary disease. One hundred and sixty patients with an obstructive jaundice for whom ultrasound (U/S), magnetic Methods resonance imaging (MRI) and Magnetic Resonance Cholangio-Pancreatography (MRCP) were performed. The final diagnosis was confirmed by surgery, tissue biopsy and/or Endoscopic Retrograde Cholangio-Pancreatography (ERCP) in some cases. Of the 164 patients, 102 (62.2%) were found to have choledocholithiasis, 42 patients (25.6%) with Results benign stenosis and 20 patients (12.2%) had cholangiocarcinomas. Regarding choledocholithiasis, U/S examination showed a diagnostic accuracy of 80.15% with sensitivity of 71.08% and a specificity of 95.83 %. Conversely, MRCP showed a diagnostic accuracy of 93.89%, sensitivity of 93.97% and a specificity of 93.75 %. Regarding benign stenosis: U/S showed a diagnostic accuracy of 78.62% with a sensitivity of 16.67 % and a specificity of 97.29%. The diagnostic accuracy of MRCP was 93.13%, with a sensitivity of 90% and a specificity of 94.05%. In malignant stenosis: of the 20 patients with cholangiocarcinomas, 6 were localized in the upper third or hilar biliary tract (Klatskin tumor), 4 in the mid third and 10 in the distal third of the common bile duct (CBD). The diagnostic accuracy of US in malignant stenosis was 93.13%, with a sensitivity of 61.12% and a specificity of 98.23%. For MRCP, the diagnostic accuracy in detecting malignant stenosis was 93.89%, with a sensitivity of 72.23% and specificity of 97.34%. In all cases, no difference was noticed when comparing US and MRCP.

**Conclusion** Lithiasis was the most common cause of extra-hepatic intrinsic biliary obstructions. U/S is considered the first choice option in the diagnostic imaging of obstructive disease. If laboratory and clinical findings are supported by U/S, ERCP is required for therapeutic purposes, or if necessary surgery is performed. Ultrasound is highly reliable for ruling out benign stenosis, though not for demonstrating their presence. MRCP is required only for staging of malignant stenosis, or if the suspicion posed by clinical and laboratory findings is not confirmed at U/S.

**Key words** Ultrasound, MRCP, extra-hepatic intrinsic biliary obstruction.

#### Introduction

**P** valuation of obstructive jaundice is a common clinical problem. Often, the initial problem is to distinguish between intrahepatic and extrahepatic biliary obstruction <sup>(1)</sup>. Extra-hepatic Biliary obstruction may be due to a variety of causes including choledocho-lithiasis, tumors (pancreatic head cancer,

ampullary cancer, and cholangiocarcinoma), and trauma, including injury after gall bladder surgery, with choledocolithiasis being the most common cause <sup>(2)</sup>. Many studies have shown that clinical data such as history, physical examination, and laboratory tests can accurately identify up to 90% of patients whose jaundice is caused by extrahepatic obstruction <sup>(3-11)</sup>.

Although history, laboratory investigations and imaging techniques may help to differentiate benign from malignant biliary strictures, it remains a clinical challenge <sup>(12)</sup>.

The assessment of extra-hepatic obstruction often require the use of various imaging modalities to confirm the presence, level and cause of obstruction and aid in treatment planning. The various imaging modalities can be classified into direct and indirect techniques <sup>(13)</sup>. The former are more invasive, and include ERCP and Percutaneous Transhepatic Cholangiography (PTC). They carry a higher associated risk, but have the added ability to sample tissue and perform therapeutic maneuvers, such as biliary drainage with stenting or stone removal (14-16), but with risk of morbidity 1-7% such as pancreatitis, cholangitis, perforation, bleeding and biliary leak, and mortality rate of 0.2-1.0 % and unsuccessful cannulation of the ducts in 3-9% <sup>(17-20)</sup>. Also, direct techniques are limited to the evaluation of the intrinsic biliary tract and cannot define the presence of extrinsic compression of the biliary tree by surrounding structures. Indirect techniques such as Ultrasound, CT scan and MRCP improve image quality while at same time maintain a low risk profile <sup>(1)</sup>.

Trans-abdominal ultrasound is the first-line imaging investigation in patients with jaundice or right upper-quadrant pain <sup>(21-23)</sup>. Dilated ducts are usually taken as indirect evidence of biliary obstruction. The presence of normal ducts, however, does not exclude obstruction <sup>(23)</sup>; this is mainly because biliary obstruction may not be accompanied by dilatation of the CBD, conversely, the CBD increases in diameter in response to cholecystectomy and aging <sup>(24-27)</sup>. Despite these exceptions, ductal dilatation remains an excellent clue to biliary obstruction. Specifically, ultrasound has been shown to be highly accurate (78-98%) for detecting extrahepatic biliary obstruction <sup>(1)</sup>.

Magnetic Resonance Cholangio-Pancreatography (MRCP) is widely performed as a primary imaging modality for the assessment of obstructive jaundice and other benign or malignant bilio-pancreatic ducts abnormalities. The primary MRCP application is the evaluation of biliary obstructions due to choledocholithiasis, iatrogenic strictures, cholangiocarcinoma or pancreatic carcinoma <sup>(28)</sup>.

The objective of the study is to compare the diagnostic accuracy, sensitivity and specificity of ultrasound and MRCP in patients with suspected intrinsic biliary obstruction.

# Methods

This prospective study was done on 164 patients (76 males and 88 females) with an age range 24-70 years (mean age is 56 years) suffering from obstructive jaundice in Al-Imamian Al-Kadhimyian Medical City from June 2010 to October 2012.

All the patients included in this study had clinical and laboratory findings suggestive of obstructive jaundice (biliary colic, jaundice, increase of serum bilirubin level above the normal limit of 2 mg/dl), all the patients being referred to radiology department by general surgeon or gastroenterologist after full clinical and laboratory examination. All the patients underwent US and MRCP examination. Any patients with positive clinical and laboratory findings of obstructive jaundice and negative ultrasound examination were excluded from the study.

Ultrasound examination: All the examinations were performed with a convex multi-frequency probe of 3-5 MHz (HD 11XE, Philips medical system). The US study was done in the supine position after adequate period of fasting for at least 6-8 hours. The ultrasound findings were classified into 3 categories: Biliary stones, benign stenosis (revealed as smooth tapering of the biliary ducts) and malignant stenosis (Irregular or eccentric wall thickening or intraluminal vegetations or isoechogenic mass, associated with an abrupt interruptions and dilatation of the biliary tree).

MRI examination: All MRI examinations were performed with 1.5 Tesla system (MAGNETOM Avanto, Siemens medical system) also after enough period of fasting for at least 6 hours. MRCP protocol consisted of axial and coronal images (source images), and post processing of these images by means of MIP reconstruction, so as to obtain optimal visualization of the biliary tree. The mean performance time was 20-25 minutes. MRCP findings were also classified into 3 categories: biliary stones (seen as endoluminal round or oval-shaped filling defects with low intensity signal, surrounded by the high signal intensity of the bile), benign stenosis (smooth and concentric or showed distal convexity and gradual and symmetric caliber restriction) and (malignant stenosis (characterized by an abrupt irregular and eccentric interruption of the biliary tract with upper abnormal dilatation and lower regular caliber were considered malignant).

The final diagnosis of all the patients was proved by ERCP, surgery and histopathology and the results of ultrasound and MRCP were compared. Test performance characteristics: Statistical analysis was performed using the program SPSS (version 11 for Microsoft window). Statistical significance was assumed at level of (P < 0.05). The sensitivity is the conditional probability that a diseased person has a positive test results. Its value can be changed by changing the cutoff point for positive test results. The specificity is the conditional probability that a disease free person has a negative test results. Positive predictive value (PPV) is the conditional probability that a person with a positive test results is truly diseased. Its value depends on the cutoff for positive test result and the prevalence of the disease in the screened population. predictive value (NPV), Negative is the conditional probability that a person with a negative test results is truly free of the disease.

# Results

Of the 164 patients 102 (62.2%) were found to have choledocholithiasis, 42 patients (25.6%) with benign stenosis and 20 patients (12.2%) had cholangiocarcinomas

Regarding choledocholithiasis, ultrasound examination showed a diagnostic accuracy of 80.15% with sensitivity of 71.08% and a specificity of 95.83 % (Table 1). Four false positives were due to abnormal refraction of the wall. The 24 false negative were related to calculi of less than 2mm in size located in the distal area and/or to the patients' morphological type. Conversely, MRCP showed a diagnostic accuracy of 93.89%, sensitivity of 93.97% and a specificity of 93.75 % (Table 1). The 6 false positive were due to a small cholangiocarcinoma in the distal area in 1 patient and 1 inflammatory stenosis in the ampulla in the other 2 patients, which were considered calculi. The 4 false negatives were due to pneumobilia (intra-ductal air bubbles) disguising a stone in 2 patients, and in the other 2 due to calculi of less than 3mm. There is statistically insignificant difference between U/S and MRCP in choledocholithiasis (P = 0.286). Fig. 1 shows U/S and MRCP images in 37 years old female with CBD stone.

Benign stenosis: of the 42 patients with benign stenoses, 22 showed an iatrogenic stenosis as a result of laparoscopic cholecystectomy (in 14 patients), gastric resection (in 2 patients), bilioenteric anastomosis (in 2 patients), and after ERCP (in 4 patients). Six had an obstructive cholangitis, and 14 patients had stenosis in the ampullary region resulting from inflammation and benign tumors. Ultrasound showed a diagnostic accuracy of 78.62% with a sensitivity of 16.67 % and a specificity of 97.29% (Table 1). The 4 false positive were recorded due to misdiagnosis of a malignant stenosis. On the 24 false negative were due to difficulties of the ultrasound in the visualization of distal CBD. The diagnostic accuracy of MRCP was 93.13%, with a sensitivity of 90% and a specificity of 94.05% (Table 1). The 6 false positive were due to misdiagnosis of a malignant stenosis in 2 patients and microlithiasis and dilatation of main pancreatic duct in the other 4 patients. The 4 false negative were due to artifacts from magnetic susceptibility, overlapping surgical clips and bowel gas, which prevent identification of benign stenosis. In benign stenosis comparing ultrasound and MRCP a statistically significant difference was not obtained (P = 0.999). Fig. 2 shows ultrasound and MRCP images in 42 years old female with benign stricture in the CBD.

In malignant stenoses: of the 20 patients with cholangiocarcinomas, 6 were localized in the upper third or hilar biliary tract (Klatskin tumor), 4 in the mid-third and 10 in the distal third of the CBD. The diagnostic accuracy of ultrasound in malignant stenosis was 93.13%, with a sensitivity of 61.12% and a specificity of 98.23% (Table 1). The 4 false positive were due to benign stenosis considered malignant, while 8 false negatives were due to a malignant stenosis misinterpreted as extrinsic compression. For MRCP, the diagnostic accuracy in detecting malignant stenosis was 93.89%, with a sensitivity of 72.23%

and specificity of 97.34% (Table 1). The 4 false positives were due to misdiagnosis of benign stenosis considered malignant, whereas the 4 false negative were due to a small stenosis in 2 patients, and in the other 2 due to overlap artifacts (surgical clips and bowel gas). Comparison of ultrasound and MRCP, the analysis of data did not show a statistically significant difference (P = 0.635). Fig. 3 shows 2 MRCP images in 2 different patients with malignant stricture in the distal and proximal CBD.

Table 1. Diagnostic accuracy, sensitivity and specificity of MRCP and US in Cholelithiasis, benign
stenosis and malignant stenosis

Feature	Stone		Benign stenosis		Malignant stenosis	
reature	U/S	MRCP	U/S	MRCP	U/S	MRCP
Number	102	102	42	42	20	20
True +ve	74	92	14	32	8	12
False –ve	24	4	24	4	8	4
False +ve	4	6	4	6	4	4
Diagnostic accuracy (%)	80.1	93.89	78.62	93.13	93.13	93.89
Sensitivity (%)	71.08	93.97	16.67	90	61.12	72.23
Specificity (%)	95.83	93.75	97.29	94.05	98.23	97.34
PPV (%)	94.87	93.88	77.78	84.21	66.67	75
NPV (%)	72.09	93.93	83.56	96.83	94.73	97.3
<i>P</i> value	0.286		0.999		0.635	

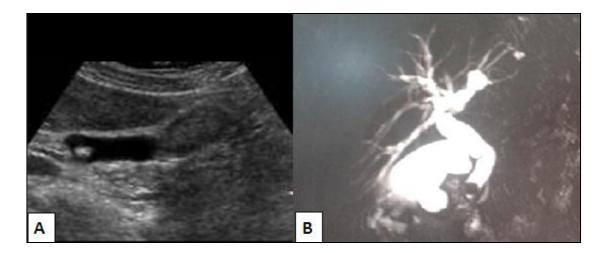

Fig. 1. 37 years old female presented with obstructive jaundice caused by stone in the CBD. A: U/S image and B: MRCP image

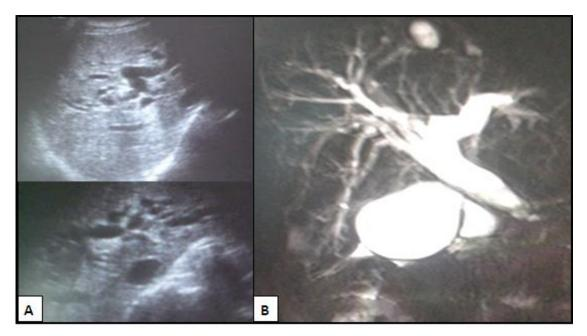

Fig. 2. 42 years old female presented with obstructive jaundice caused A: U/S image show dilated intra-hepatic & extra-hepatic bile ducts. B: MRCP image show dilated intra-hepatic & extra-hepatic bile ducts with smooth tapering at the distal part of the CBD. This case is proved to be benign stricture in CBD

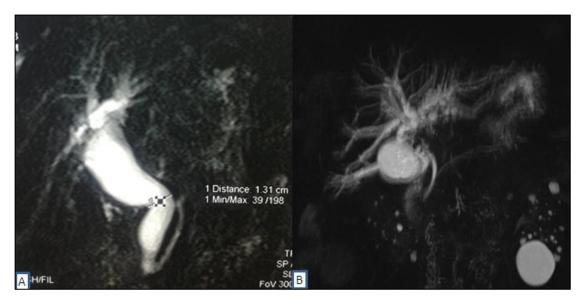

Fig. 3. MRCP in 2 different patients with malignant stricture due to cholangiocarcinoma. A: 54 years old male with distal CBD stricture. B: 62 years old male with proximal CBD stricture

# Discussion

Jaundice is a common problem in medical and surgical gastroenterological practice. The surgical jaundice can be caused by the obstruction of the bile duct as with gall stones, strictures, malignancy, such as cholangiocarcinoma (in which the jaundice is persistent and progressive), periampullary carcinoma, carcinoma gall bladder and carcinoma head of pancreas. Obstructive jaundice is common amongst females and Choledocholithiasis is the commonest benign cause <sup>(29)</sup>.

Ultrasound is the imaging tool of choice for evaluation of the biliary system and is accurate

in diagnosing cholelithiasis in 97% of cases <sup>(30)</sup>. Previously reported studies showed a sensitivity range of 20-80% (31-34); these wide ranges of differences in sensitivity among various case series are partially attributable to the impossibility of approaching the distal CBD and ampullary region in obese patients and patients with abdominal meteorism, as well as to the variability of the US technique applied. The high sensitivity in our case series presumably derived from the change in patient's morphology and quality of the device. Since our data show that U/S and MRCP have the same diagnostic potential in choledocholithiasis, the purpose of US is to select candidates for therapeutic ERCP without proceeding to MRCP <sup>(33)</sup>. In our opinion, however, MRCP should only be applied for the correction of possible false negative cases from ultrasound. MRCP, for its high diagnostic value, is necessary in patients showing equivocal clinical and laboratory findings and negative U/S prior to performing ERCP, which is invasive procedure. Our data on MRCP diagnostic sensitivity and accuracy, specificity are comparable to the previously reported literature <sup>(32,35-41)</sup>, the lowest figures for sensitivity, reported by Little et al <sup>(32)</sup> and Stiris et al <sup>(35)</sup> were due to their initial inexperience in accurately detecting small calculi in the distal CBD, and not to the limitations of MRCP.

MRCP and ultrasound virtually resolve almost all and have diagnostic problems, therefore considerably restricted the role of diagnostic ERCP. Although most authors make no distinction among the types of biliary stenosis, we subdivided them into malignant and benign stenosis, and the diagnostic value of the imaging techniques was assessed for each type, also considering that clinical and laboratory findings frequently overlap at disease onset.

The analysis of data in benign stenosis shows how diagnostic result for MRCP overlap, whereas US is highly reliable for ruling out benign stenosis, though not for demonstrating their presence. In our U/S study of benign stenosis, we obtained fair accuracy, high specificity and low sensitivity. The high

specificity was attributable to the capability of U/S to detect true negatives in benign stenosis, thus showing the cause of the obstruction by calculi or malignant stenosis. The low sensitivity figures are to be related to intrinsic limitations of the methodology, which, though showing the indirect signs of stenosis (38,42), do not allow for optimal visualization of the distal CBD and the ampullary region, which is where benign stenosis are often localized. However, our comparison of U/S and MRCP reveals performance, overlapping though MRCP performed better in detecting true positives. MRCP's diagnostic accuracy, sensitivity and specificity are always high and higher than those reported by Arslan et al (43), who compare MRCP and ERCP in 78 patients with obstruction and reported a sensitivity and specificity of 86.4% and 82.4% respectively for benign stenosis.

In our study, MRCP and U/S performed on an equal level in detecting true negatives and positives in malignant stenosis. In the literature, the majority of U/S studies on malignant stenosis demonstrate a high sensitivity, and specificity and diagnostic accuracy, though-in contrast to our study- extrinsic and intrinsic causes of obstruction are examined together. Sharma et al <sup>(44)</sup> obtained a sensitivity and specificity for U/S of 94% and 96% respectively; these high figures are attributed to the prevalence of patients with GB carcinoma and pancreatic head carcinoma. Chamberlain et al (45) reported a sensitivity of 93% and specificity of 99% for U/S in the identification of the obstruction site and portal involvement when occurring. Bloom et al (46) reported a sensitivity and specificity of 98% and these high figure because both intraand extra-hepatic cholangiocarcinomas are included in this study. In our study, US showed high diagnostic accuracy and specificity and relatively low sensitivity. These low values were presumably related to the small dimension of some cholangiocarcinomas (only showed by dilatation of the biliary ducts at US) and /or there localization in the distal CBD, a region of difficult approach for US. Our data on MRCP can be

compared with those reported on malignant stenosis by Arslan<sup>(43)</sup> (sensitivity of 88.6% and a specificity of 94.1%) and slightly lower than those by Little et al <sup>(32)</sup> (diagnostic accuracy, sensitivity and specificity of 97%,93% and 100%), Lomas et al <sup>(36)</sup> (sensitivity of 100% and specificity of 98%) and Hussein et al (38) (sensitivity and specificity of 100%); it must be born in mind that Lomas and Hussein do not make a distinction between benign and malignant stenosis. Our low sensitivity figures (72%) were due to the presence of small cholangiocarcinomas. Liang et al <sup>(47)</sup> showed the diagnostic accuracy of MRCP in malignant obstruction was 82.9%, and MRCP was found to have high diagnostic specificity for determining the location and extent of obstruction.

In conclusion, the most common cause of extrahepatic intrinsic biliary obstruction was choledocholithiasis. Ultrasound is still the first choice imaging procedure of biliary obstructive disease, as it can shape the subsequent diagnostic and therapeutic approach, its high specificity, above MRCP in cases of lithiasis, allows patients to be referred directly for either ERCP or surgery. However, owing to its low sensitivity in most of the benign stenoses and distal CBD disease, where the clinical and laboratory suspicion is strong and unsupported by ultrasound and/or in the presence of conditions affecting ultrasound performance, and for a thorough staging evaluation of malignancy, MRCP is required.

# References

- Tse F, Barkun JS, Romagnuolo J, et al. Nonoperative imaging techniques in suspected biliary tract obstruction. HPB (Oxford). 2006; 8(6): 409-25.
- Kaltenthaler EC, Walters SJ, Chilcott J, et al. MRCP compared to diagnostic ERCP for diagnosis when biliary obstruction is suspected: a systematic review. BMC Med Imaging. 2006; 6: 9. doi:10.1186/1471-2342-6-9.
- **3.** Chopra S, Chintapalli KN, Ramakrishna K, et al. Helical CT cholangiography with oral cholecystographic contrast material. Radiology. 2000; 214: 596-601.
- Soto JA, Alvarez O, Munera F, et al. Diagnosing bile duct stones: comparison of unenhanced helical CT, oral contrast-enhanced CT cholangiography, and MR cholangiography. AJR Am J Roentgenol. 2000; 175: 112-34.

- Onken JE, Brazer SR, Eisen GM, et al. Predicting the presence of choledocholithiasis in patients with symptomatic cholelithiasis. Am J Gastroenterol. 1996; 91: 762-7.
- **6.** Kim KH, Kim W, Lee HI, et al. Prediction of common bile duct stones: its validation in laparoscopic chole-cystectomy. Hepatogastroenterology. 1997; 44: 1574-9.
- 7. Liu TH, Consorti ET, Kawashima A, et al. Patient evaluation and management with selective use of magnetic resonance cholangiography and endoscopic retrograde cholangiopancreatography before laparo-scopic cholecystectomy. Ann Surg. 2001; 234: 33-40.
- Tham TC, Lichtenstein DR, Vandervoort J, et al. Role of endoscopic retrograde cholangiopancreatography for suspected choledocholithiasis in patients undergoing laparoscopic cholecystectomy. Gastrointest Endosc. 1998; 47: 50-6.
- Prat F, Meduri B, Ducot B, et al. Prediction of common bile duct stones by noninvasive tests. Ann Surg. 1999; 229: 362-8.
- **10.** Kama NA, Atli M, Doganay M, et al. Practical recommendations for the prediction and management of common bile duct stones in patients with gallstones. Surg Endosc. 2001; 15: 942-5.
- Santucci L, Natalini G, Sarpi L, et al. Selective endoscopic retrograde cholangiography and preoperative bile duct stone removal in patients scheduled for laparoscopic cholecystectomy: a prospective study. Am J Gastroenterol. 1996; 91: 1326-30.
- 12. Al-Mofleh IA, Aljebreen AM, Al-Amri SM, et al. Biochemical and radiological predictors of malignant biliary strictures. World J Gastroenterol. 2004; 10(10): 1504-7.
- Tse F, Barkun JS, Barkun AN. The elective evaluation of patients with suspected choledocholithiasis undergoing laparoscopic cholecystectomy. Gastrointest Endosc. 2004; 60: 437-48.
- Loperfido S, Angelini G, Benedetti G, et al. Major early complications from diagnostic and therapeutic ERCP: a prospective multicenter study. Gastrointest Endosc. 1998; 48: 1-10.
- Freeman ML, Nelson DB, Sherman S, et al. Complications of endoscopic biliary sphincterotomy. N Engl J Med. 1996; 335: 909-18.
- 16. Masci E, Toti G, Mariani A, et al. Complications of diagnostic and therapeutic ERCP: a prospective multicenter study. Am J Gastroenterol. 2001; 96: 417-23.
- 17. Zhi FC, Yan ZQ, Li XL et al. Prospective study of diagnostic value of magnetic resonance cholangio-pancreatography versus endoscopic retrograde cholangiopancreatography in cholangiopancreatic diseases. Chinese J Digest Dis. 2002; 3: 124-32.
- 18. Macdonald GA, Peduto AJ. Magnetic resonance imaging and diseases of the liver and biliary tract. Part 2. Magnetic resonance cholangiography, angiography, and conclusions. J Gastroenterol Hepatol. 2000; 15: 992-9
- Kareni J. The biliary tree. Sutton D (ed). Textbook of radiology and imaging. 7<sup>th</sup> ed. Vol.1. London: Churchill Livingstone; 2003. p. 715

- 20. Jimenez Cuenca I, del Olmo Martinez L, Perez Homs M. Helical CT without contrast in choledocholithiasis diagnosis. Eur Radiol. 2001; 11: 197-201
- **21.** Kim JH, Kim MJ, Park SI, et al. MR cholangiography in symptomatic gallstones: diagnostic accuracy according to clinical risk group. Radiology. 2002; 224: 410-6.
- **22.** Kumar M, Prashad R, Kumar A, et al. Relative merits of ultrasonography, computed tomography and cholangiography in patients of surgical obstructive jaundice. Hepatogastroenterology. 1998; 45: 2027-32.
- **23.** Blackbourne LH, Earnhardt RC, Sistrom CL, et al. The sensitivity and role of ultrasound in the evaluation of biliary obstruction. Am Surg. 1994; 60: 683-90.
- 24. Perret RS, Sloop GD, Borne JA. Common bile duct measurements in an elderly population. J Ultrasound Med. 2000; 19: 727-30.
- **25.** Kaim A, Steinke K, Frank M, et al. Diameter of the common bile duct in the elderly patient: measurement by ultrasound. Eur Radiol. 1998; 8: 1413-5.
- 26. Chung SC, Leung JW, Li AK. Bile duct size after cholecystectomy: an endoscopic retrograde cholangiopancreatographic study. Br J Surg. 1990; 77: 534-5.
- 27. Feng B, Song Q. Does the common bile duct dilate after cholecystectomy? Sonographic evaluation in 234 patients. AJR Am J Roentgenol. 1995; 165: 859-61.
- 28. Maccioni F, Martinelli M, Al Ansari N, et al. Magnetic resonance cholangiography: past, present and future: a review. Eur Rev Med Pharmacol Sci. 2010; 14(8): 721-5.
- **29.** Siddique K, Ali Q, Mirza S, et al. Evaluation of the aetiological spectrum of obstructive jaundice. J Ayub Med Coll Abbottabad. 2008; 20(4): 62-6.
- **30.** Oto A, Ernst R, Ghulmiyyah L, et al. The role of MR cholangiopancreatography in the evaluation of pregnant patients with acute pancreaticobiliary disease. Br J Radiol. 2009; 82(976): 279-85.
- **31.** Migaleddu V, Virgilio G, Campisi G et al. Conventional ultrasonography versus Tissue Harmonic Imaging for the assessment of the common bile duct in cholecystectomized patients. Radiol Med. 2002; 104: 52-7.
- **32.** Little AF, Smith PJ, Lee WK et al. Imaging of the normal and abnormal pancreaticobiliary system with single-shot MR cholangiopancreatography:a pictorial review. Australas Radiol. 1999; 43: 427-34.
- **33.** Pavone P, Laghi A, Panebianco V et al. MR cholangiopancreatography: technique, indications and clinical results. Radiol Med. 1997; 94: 632-41.
- **34.** Baron TH, Fleischer DE. Past, present, and future of endoscopic retrograde cholangiopancreatography: perspectives on the National Institutes of Health consensus conference. Mayo Clin Proc. 2002; 77: 407-12.

- **35.** Stiris MG, Tennoe B, Aadl et al. MR cholangiography and endoscopic retrograde cholangiopancreatography in patients with suspected common bile duct stones. Acta Radiol 2000; 41: 269-72.
- **36.** Lomas DJ, Bearcroft PW, Gimson AE. MRcholangiopancreatography: prospective comparison of a breath-hold 2D projection technique with diagnostic ERCP. Eur Radiol. 1999; 9: 1411-7.
- 37. Lomanto D, Pavone P, Laghi A et al. Magnetic resonancecholangiopancreatography in the diagnosis of biliopancreatic diseases. Am J Surg. 1997; 174: 33-8.
- **38.** Hussein FM, Alsumait B, Aman S et al. Diagnosis of choledocholithiasis and bile duct stenosis by magnetic resonance cholangiogram. Australas Radiol. 2002; 46: 41-6.
- **39.** Calvo MM, Bujanda L, Calderon A et al. Role of magnetic resonance cholangiopancreatography in patients with suspected choledocholithiasis. Mayo Clin Proc. 2002; 77: 422-8.
- **40.** Pavone P, Laghi A, Catalano C, et al. MRI of the biliary and pancreatic ducts. Eur Radiol. 1999; 9: 1513-22.
- 41. Boraschi P, Gigoni R, Braccini G et al. Detection of common bile duct stones before laparoscopic cholecystectomy. Evaluation with MR cholangiography. Acta Radiol. 2002; 43: 593-98.
- **42.** Kim MJ, Mitchell DG, Ito K, et al. Biliary dilatation: differentiation of benign from malignant causes - value of adding conventional MR imaging to MR cholangiopancreatography. Radiology. 2000; 214: 173-81.
- **43.** Arslan A, Geitung JT, Viktil E et al. Pancreaticobiliary diseases. Comparison of 2D single-shot turbo spin-echo MR cholangiopancreatography with endoscopic retrograde cholangiopancreatography. Acta Radiol. 2000; 41: 621-26.
- **44.** Sharma MP, Ahuja V. Aetiological spectrum of obstructive jaundice and diagnostic ability of ultrasonography: a clinician's perspective. Trop Gastroenterol. 1999; 20: 167-69.
- **45.** Chamberlain RS, Blumgart LH. Hilar cholangio-carcinoma: a review and commentary. Ann Surg Oncol. 2000; 7: 55-66.
- **46.** Bloom CM, Langer B, Wilson SR. Role of US in the detection, characterization, and staging of cholangiocarcinoma. Radiographics. 1999; 19:1199-218
- 47. Liang C, Mao H, Wang Q, et al. Diagnostic performance of magnetic resonance cholangiopancreatography in malignant obstructive jaundice. Cell Biochem Biophys. 2011; 61(2): 383-8.

E-mail: <u>Dr a mohammed@yahoo.com</u> Received 25<sup>th</sup> Jun. 2013: Accepted 25<sup>th</sup> Nov. 2013